

FIG. 1

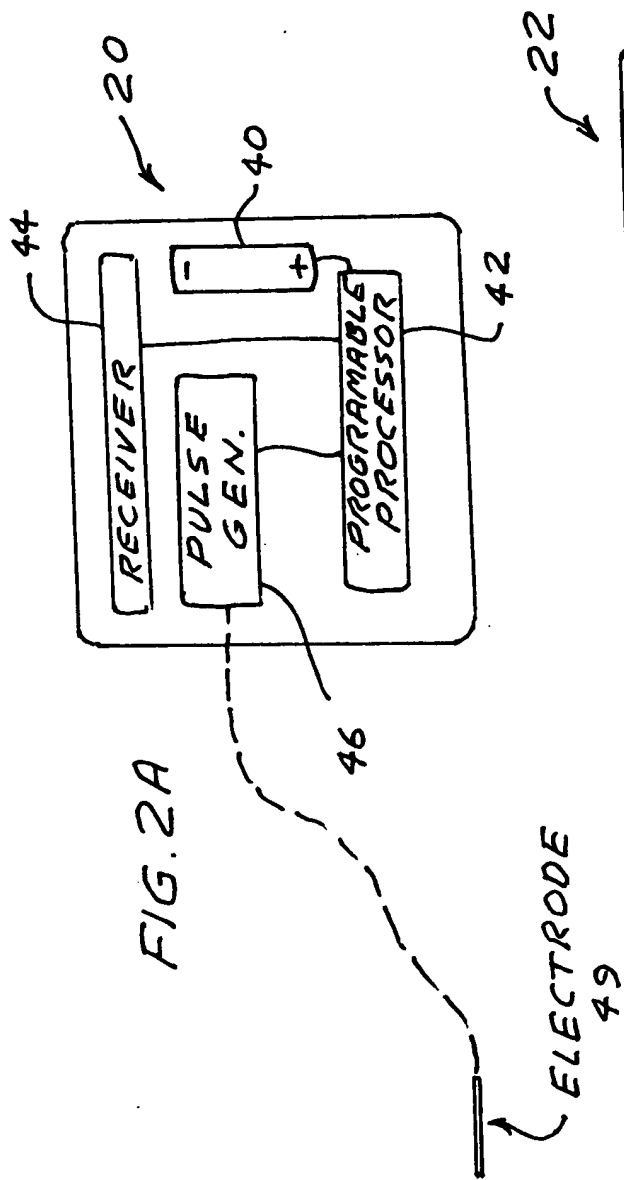

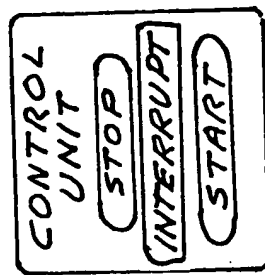

FIG. 2B

Time = 5-20 Minutes



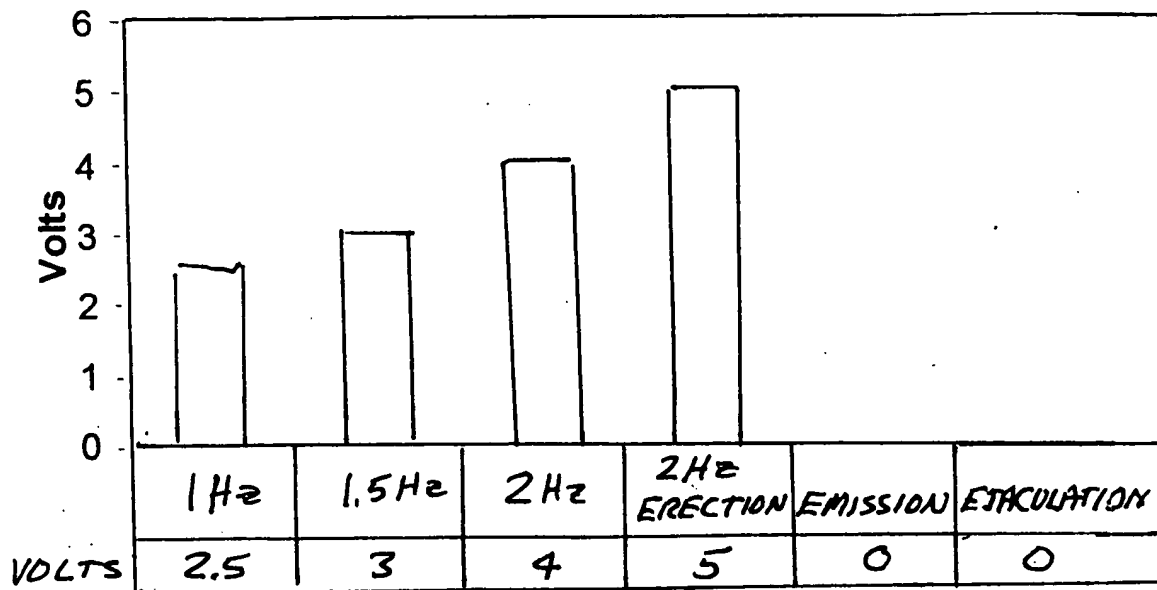

Pulse Width = 0.1 Seconds

FIG. 3A

Time = 5-20 Minutes

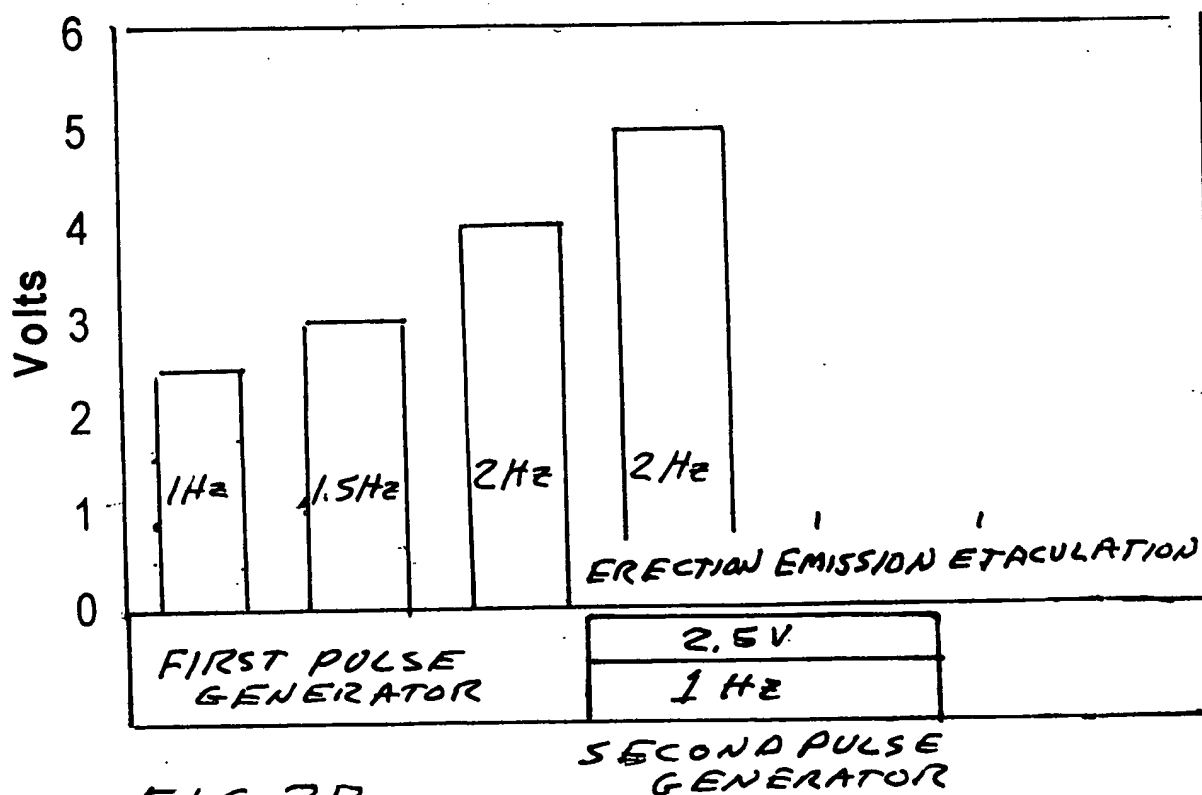

FIG. 3B

FIG. 4A

PRIOR
ART



ANTERIOR
ASPECT

LEFT LATERAL VIEW

CERVICAL CURVATURE
(CONCAVE)
7 VERTEBRAE; C1-C7

SPINOUS
PROCESS

TRANSVERSE
PROCESS

THORACIC CURVATURE
(CONCAVE)
12 VERTEBRAE; T1-T12

INTERVERTEBRAL
DISCS

INTERVERTEBRAL
FORAMEN

LUMBAR CURVATURE
(CONCAVE)
5 VERTEBRAE; L1-L5

SACRUM (CONVEX)
5 FUSED VERTEBRAE

COCCYX
4 FUSED VERTEBRAE



ANTERIOR VIEW

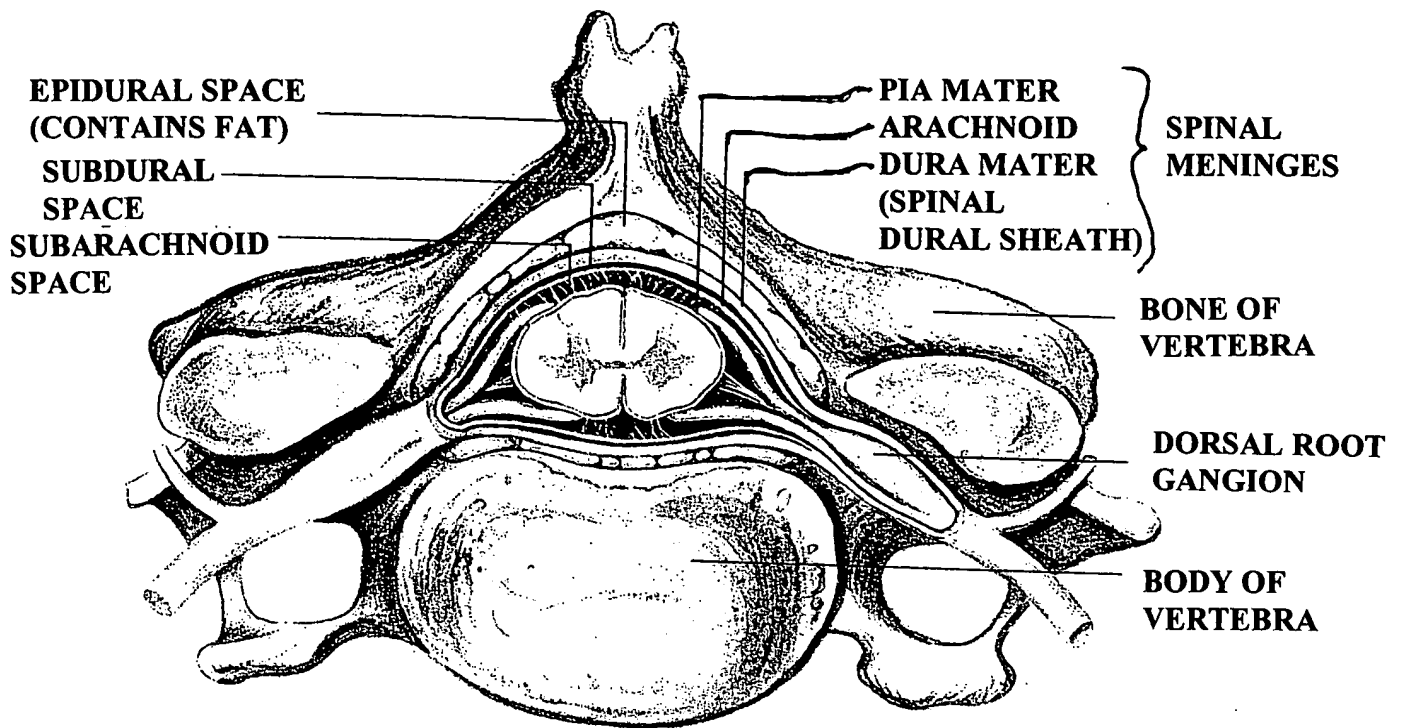

FIG. 4B
PRIOR ART



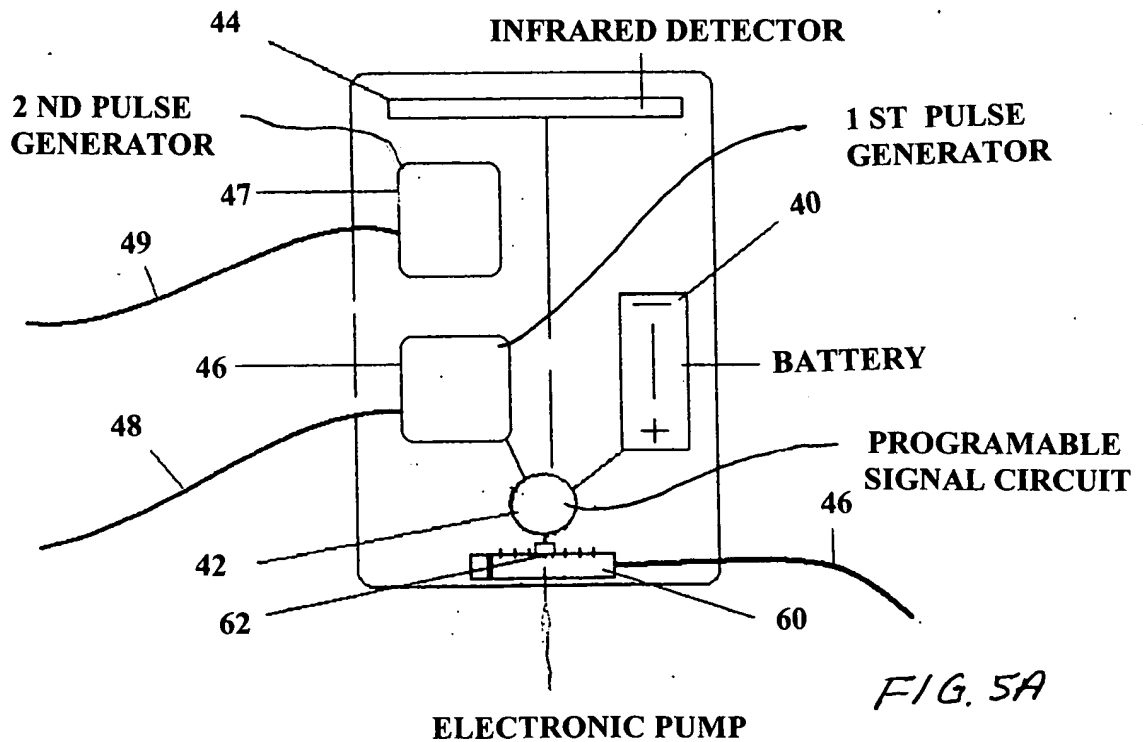

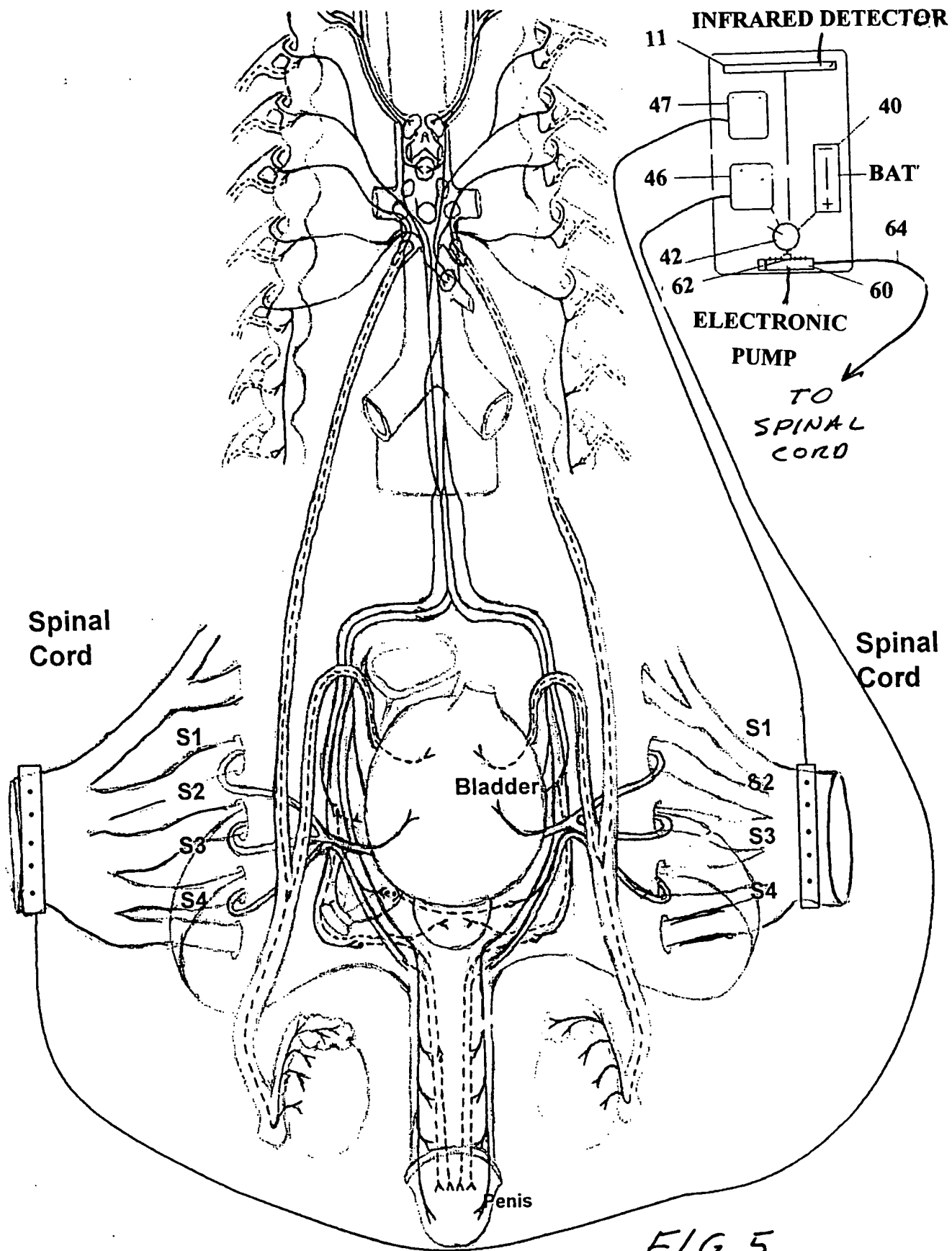

FIG. 5

